

S. N O.	OPD NO.	Name Age/sex	Diagnosis	Radiographic findings	Treatment plan		
1.	987867	Rinki 22/F	chronic periapical abscess	IOPAR revealed well defined, large radiolucency in periapical region involving 21 and 22.	Root canal treatment to be performed with intracanal medicament for 14days followed by prosthesis.		
2.	99345	Sohan kumar 42/M	Asymptomatic apical periodontitis		Guided Root canal treatment followed by a good crown prosthesis 		
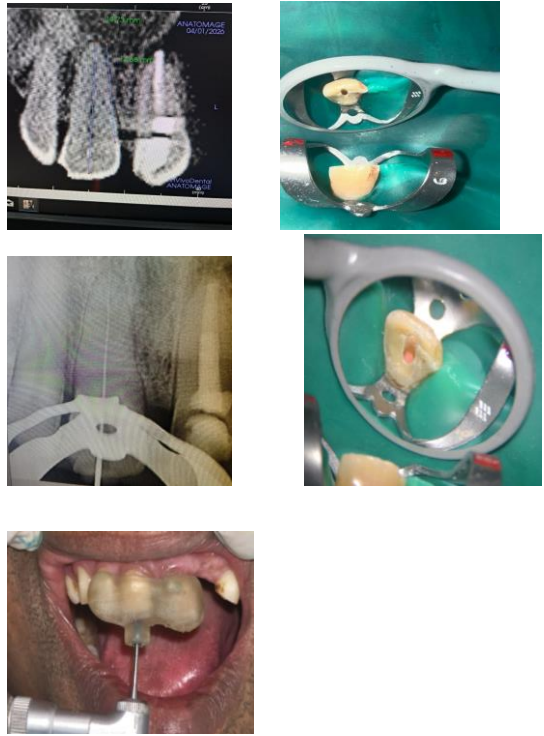

3.	102303	Ravi Shankar Roy 41/M	Pulpal necrosis with chronic periapical abscess wrt 11 12				